How to manage patients with MK (Microbial Keratitis)



INFLAMMATORY AND INFECTIOUS EVENT

WHAT YOU NEED TO KNOW

Slit Lamp Viewing:

- With fluorescein, cobalt filter and yellow barrier filter. Optical section to assess depth
- Medium/high magnification (16 25x)
- **Direct illumination**

Grading:

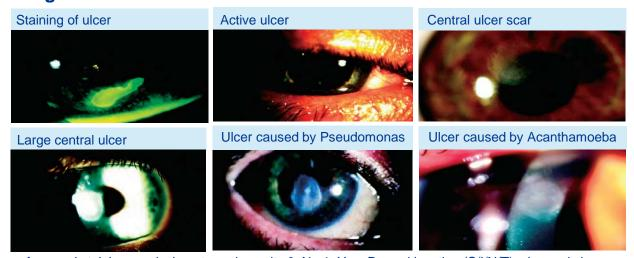

Area of corneal staining overlaying stromal opacity 0: No 1: Yes. Record location (S/I/N/T), size and shape

Incidence:

- RGP DW 0.03%, hydrogel DW 0.05%, hydrogel EW 0.96%, SiH EW 0.2% (Morgan et al, 2005)
- RGP DW 0.01%, hydrogel DW 0.02%, SiH DW 0.12%, hydrogel EW 0.20%, SiH EW 0.25% (Stapleton et al, 2008)

Aetiology:

Infection of compromised cornea (epithelial break, hypoxia) from invasion of bacteria (especially pseudomonas spp. - principally aeruginosa), virus, fungus or amoebae with excavation of corneal epithelium, Bowman's layer and stroma with infiltration and necrosis of tissue

Symptoms:

- Severe pain with rapid onset, photophobia, epiphora, severe redness, reduced vision (depends on location), discharge, lid puffiness
- No improvement after lens removal, pain usually increases

Risk factors:

EW, hypoxia, poor compliance and hygiene, swimming/showering in lenses, tap water, not storing case dry, male, smoking, trauma, poor general and ocular health (diabetes, respiratory disease), warm climates, socio-economic class, longer wearing periods, delay seeking treatment, high ametropia (>5D), younger age (15-25 years), lens case contamination, environmental influences

Signs:

- Full thickness epithelial defect with underlying infiltrate, Bowman's layer and stroma affected
- Generally central, large (>1mm), unilateral, irregular appearance
- Severe hyperaemia
- Anterior chamber activity (flare, hypopyon)
- Discharge and lid oedema

Page 1



How to manage patients with MK (Microbial Keratitis)

WHAT YOU NEED TO RECOMMEND TO YOUR PATIENTS

Recommendations:

- Immediate discontinuation of lens wear lenses and case not to be reused
- Ocular emergency urgent referral for ophthalmological investigation; corneal scrape, close monitoring and medical treatment
- Intensive round the clock treatment, with possible hospital admission (antimicrobial, cycloplegic, analgesic, topical steroids only when infection under control)
- No patching
- Advise about risk factors improve hygiene, care regimen and avoid tap water
- Case replacement and hygiene (including rubbing & tissue wiping)
- Refit with DD, advise against overnight wear

Prognosis:

- Variable often resolves with scar and vascularisation; depends on causative organism
- Improved with rapid intervention
- 14% lose 2 lines or more best corrected VA; depends on scar location and severity of infection
- Vision loss is less likely to occur in DD than in reusable soft CL users

Differential Diagnosis:

Contact Lens Peripheral Ulcer (CLPU), dense corneal staining (epithelial plug), corneal abrasion

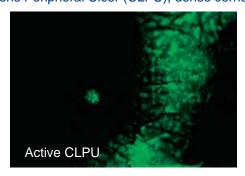

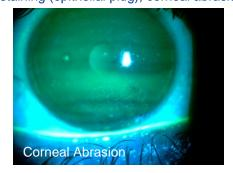

NOTE: Microbial keratitis is also known as infected corneal ulcer, corneal abscess, suppurative keratitis, infectious keratitis, ulcerative keratitis

HOW TO FIND OUT MORE

- Click <u>here</u> for a general refresher on slit lamp techniques
- Click here to watch our educational video on slit lamp examination using optical section



How to manage patients with MK (Microbial Keratitis)

PATIENT CASE STUDY



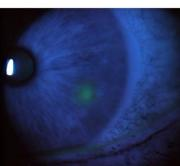

Patient JC is a 20-year-old male student who has worn monthly replacement hydrogel lenses for the past three years.

He attends for an emergency appointment late afternoon wearing his lenses and complaining of a very painful, watery red eye since this morning. He is suffering from intense photophobia making examination difficult.

JC reports he has been wearing his lenses regularly overnight.

Quiz:

- 1. What slit-lamp techniques might you use to examine this patient's cornea?
- A. Fluorescein and cobalt blue filter
- C. Optical section

- B. Direct illumination and medium/high magnification
- D. All of these
- 2. Which of the following features of suspected microbial keratitis would you record?
- A. Shape and size of ulcer
- C. Underlying stromal opacity

- B. Location
- D. All of these
- 3. What is the most likely risk factor associated with MK in this patient?
- A. Poor lens fit
- C. Delay seeking treatment

- B. Overnight wear
- D. Trauma
- 4. Which of the following management options would you be most likely to choose?
- A. Advise to leave lenses out for a week then resume
- C. Refer urgently for ophthalmological investigation
- B. Refit with silicone hydrogel lens and continue wear
- D. Patch the eye and see again in two days' time

Correct answers:

- 1: D. All of these techniques have a role in assessing microbial keratitis and in differential diagnosis.
- 2: D. All of these features, ideally supported by ocular photography, should be recorded.
- 3: B. Overnight wear is the most obvious risk factor involved although the aetiology may be multi-factorial.
- 4: C. Refer urgently as an ocular emergency for corneal scrape, close monitoring and medical treatment.



How to manage patients with MK (Microbial Keratitis)

FURTHER READING/REFERENCES

Bacterial keratitis

Clinical Management Guidelines. Microbial Keratitis. College of Optometrists. Bacterial/Fungal: CLICK HERE TO ACCESS

Chalmers RL, Hickson-Curran SB, Keay L et al. Rates of adverse events with hydrogel and silicone hydrogel daily disposable lenses in a large postmarket surveillance registry: the TEMPO Registry. Invest Ophthalmol Vis Sci 2015;56:1 654-63. CLICK HERE TO **ACCESS**

Stapleton F, Keay L, Edwards K et al. The epidemiology of microbial keratitis with silicone hydrogel contact lenses. Eye Contact Lens 2013;39:1 79-85. CLICK HERE TO ACCESS

Shovlin JP, Argüeso P, Carnt N et al. Ocular surface health with contact lens wear. Cont Lens Anterior Eye 2013;36 Suppl 1:S14-21. **CLICK HERE TO ACCESS**

Stapleton F, Edwards K, Keay L et al. Risk factors for moderate and severe microbial keratitis in daily wear contact lens users. Ophthalmology. 2012;119:8 1516-21.

CLICK HERE TO ACCESS

Willcox MD. Management and treatment of contact lens-related Pseudomonas keratitis. Clin Ophthalmol 2012;6 919-24. CLICK HERE TO ACCESS

Stapleton F and Carnt N. Contact lens-related microbial keratitis: how have epidemiology and genetics helped us with pathogenesis and prophylaxis. Eye 2012;26 2:185-93.

CLICK HERE TO ACCESS

Chalmers RL, Keay L, Long B et al Risk factors for contact lens complications in US clinical practices. Optom Vis Sci 2010;87:10 725-

CLICK HERE TO ACCESS

Fleiszig SM and Evans DJ. Pathogenesis of contact lens associated microbial keratitis. Optom Vis Sci 2010; 87:4 225-32. **CLICK HERE TO ACCESS**

Keay L, Edwards K and Stapleton F. Signs, symptoms, and comorbidities in contact lens-related microbial keratitis. Optom Vis Sci 2009;86:7 803-9.

CLICK HERE TO ACCESS

Edwards K, Keay L, Naduvilath T et al. Characteristics of and risk factors for contact lens-related microbial keratitis in a tertiary referral hospital. Eye 2009;23:1 153-160.

CLICK HERE TO ACCESS

Stapleton F, Keay L, Edwards K et al. The incidence of contact lens-related microbial keratitis in Australia. Ophthalmology 2008;115:10 1655-62.

CLICK HERE TO ACCESS

Dart JK, Radford CF, Minassian D et al. Risk factors for microbial keratitis with contemporary contact lenses: a case-control study. Ophthalmology 2008;115:10 1647-54.

CLICK HERE TO ACCESS



How to manage patients with MK (Microbial Keratitis)

FURTHER READING/REFERENCES

Keay L, Stapleton F and Schein O. Epidemiology of contact lens-related inflammation and microbial keratitis: a 20-year perspective. Eye Contact Lens 2007;33:6 Pt 2 346-53. CLICK HERE TO ACCESS

Efron N and Morgan PB. Rethinking contact lens associated keratitis. Clin Exp Optom 2006;89:5 280-98. CLICK HERE TO ACCESS

Morgan P, Efron N, Hill E et al. Incidence of keratitis of varying severity among contact lens wearers. Br J Ophthalmol 2005; 89:430-36 **CLICK HERE TO ACCESS**

Morris J. Therapeutics in practice. The contact lens-related red eye: Part 2. Optometry Today 2004;10 September 32-37. **CLICK HERE TO ACCESS**

Watson S. Ocular therapeutic case studies: differential diagnosis and management of microbial keratitis. Optometry Today 2002;3 May, 26-31.

CLICK HERE TO ACCESS

Fungal keratitis

FlorCruz NV and Evans JR. Medical interventions for fungal keratitis. Cochrane Database Syst Rev 2015;4:CD004241. **CLICK HERE TO ACCESS**

Tu EY and Joslin CE. Recent outbreaks of atypical contact lens-related keratitis: what have we learnt? Am J Ophthalmol 2010;150:5

CLICK HERE TO ACCESS

Acanthamoeba keratitis

Clinical Management Guidelines. Microbial Keratitis. College of Optometrists. Acanthamoeba: CLICK HERE TO ACCESS

Alkharashi M, Lindsley K, Law HA et al. Medical interventions for acanthamoeba keratitis. Cochrane Database Syst Rev 2015;2:CD010792.

CLICK HERE TO ACCESS

Dart JK, Saw VP and Kilvington S. Acanthamoeba keratitis: diagnosis and treatment update 2009. Am J Ophthalmol 2009;148:4 487-

CLICK HERE TO ACCESS